# **CASE REPORT**

**Open Access** 



# Urinary schistosomiasis: report of case diagnosed in bladder biopsy

Hafsa Chahdi<sup>\*</sup>, Amal Damiri, Mohamed Reda El Ochi, Mohamed Allaoui, Abderrahmane Al Bouzidi and Mohamed Oukabli

# Abstract

Background: Urinary schistosomiasis is a common parasitic disease in endemic countries.

**Case presentation:** We report the case of a patient who was on a working trip to Mauritania. This parasitosis, suspected in the presence of hematuria and the notion of stay in an endemic zone, was confirmed by the presence of Schistosoma heamatobium eggs during the histological examination of the bladder biopsy performed after cystoscopy, highlighting a bilharzial granuloma and of course, the diagnosis was confirmed by the presence of eggs during the direct examination of the freshly collected urine.

**Conclusions:** It should be pointed out that the diagnosis of schistosomiasis must be evoked with the association of hematuria and the particular inflammatory aspect of the vesical mucosa and, of course, the notion of stay in an endemic zone.

Keywords: Schistosomia haematobium, Hematuria, Bladder diseases

# Background

Urinary schistosomiasis was discovered by Bilharz in Cairo and it is caused by the parasite *Schistosoma haematobium*. This endemic disease in 53 African countries, in the eastern Mediterranean and in India is suspected in the face of gross hematuria and confirmed by the detection of *S. haematobium* eggs. Cystoscopy, when performed, most often reveals diffuse bladder involvement that has been compared to "sugar grains" or "acne seeds" [1].

In Morocco, this pathology of importation is less well known. However, the diagnosis of bilharziasis must be mentioned and initial hematuria chart revealing a bladder tumor.

We report here an observation of a young patient who presented a pseudotumoral form of bladder schistosomiasis.

# **Case presentation**

A 25 year old man from Morocco worked in Mauritania as an engineer in a water dam for 1 year. One month

\* Correspondence: hchahdi168@gmail.com

Department of Pathology, Military General Hospital Mohammed V, Mohammed V- Souissi University, Hay Riad, 10000 Rabat, Morocco



after his return to Morocco, he has suffered abdominal pain and hematuria wrongly diagnosed in a local clinic as kidney stones.

He was admitted to a central hospital with progressive hematuria, he has benefited from a cystoscopy with biopsies. Histological examination of the biopsies revealed a granulomatous inflammatory reaction made of epithelioid and gigantocellular granulomas punctuated by eosinophilic polynuclear cells. These granulomas contain in their centers bilharzia eggs (Fig. 1).

The diagnosis was confirmed by the presence of *Schistosoma heamatobium* eggs in direct examination of fresh urine collected (Fig. 2).

# Discussion

Schistosoma is a subtype of trematodes, comprising multiple species. Of these, only five infect the human being, that is *Schistosoma mansoni*, *Schistosoma japonicum* [2–5], *S. haematobium*, *Schistosoma mekongi* and *Schistosoma intercalatum*. The first three are the most frequent. The only one that primarily infects the urinary tract is *S. haematobium*, causing urinary *schistosoma somiasis*. *S. haematobium* was discovered by a German physician, Theodor Bilharz, during an autopsy in Egypt in 1851 [5, 6]. To date, *S.haematobium* infection is still

© The Author(s). 2018 **Open Access** This article is distributed under the terms of the Creative Commons Attribution 4.0 International License (http://creativecommons.org/licenses/by/4.0/), which permits unrestricted use, distribution, and reproduction in any medium, provided you give appropriate credit to the original author(s) and the source, provide a link to the Creative Commons license, and indicate if changes were made. The Creative Commons Public Domain Dedication waiver (http://creativecommons.org/publicdomain/zero/1.0/) applies to the data made available in this article, unless otherwise stated.

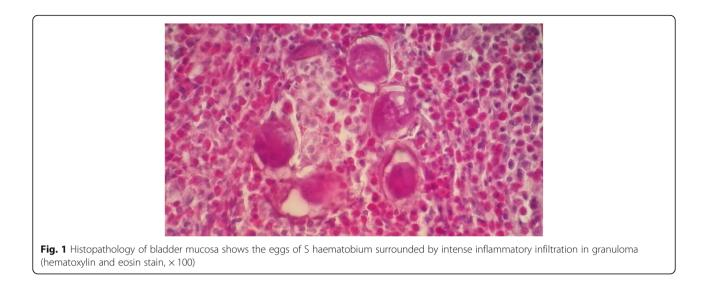

prevalent in sub-Saharan Africa and parts of the Middle East [2]. Our patient was in mauritania which is a contact point between north africa and sub-saharan africa. The life cycle of S. haematobium begins with the presence of eggs in the urine of affected patients; miracidia hatch and penetrate into intermediate hosts - snails; the development of cercariae and the release of snails into the water; the cercariae enter the human skin and migrate through the venous circulation into the liver, where the moat reaches maturity; adult flukes move to the venous plexus of the bladder, where female worms lay eggs; finally, the eggs migrate to the lining of the bladder and complete the life cycle [2, 7]. Our patient contracted the parasite through contact with contaminated water. The definite test for the diagnosis of urinary schistosomiasis is the identification of S. haematobium eggs in the urine.

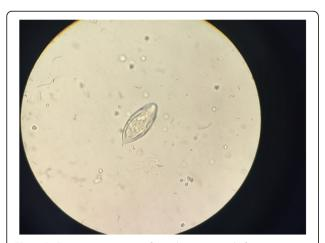

**Fig. 2** Sediment examination of a 24-h urine sample from case 1 demonstrates the diagnostic terminal spine of egg of Schistosoma haematobium (original magnification,  $\times$  400; no stain used)

Biopsy of an alleged bladder injury is another diagnostic tool. Eggs of *S. haematobium* have characteristic "terminal spines", as has been demonstrated in our clinical case where a granulomatous inflammatory reaction has been observed around bilharzia eggs [8, 9]. The most important long-term complication of urinary schistosomiasis is the predisposition to bladder cancer [2]. The most common histological type of schistosomal bladder cancer is squamous cell carcinoma [8]. As a result, *S. haematobium* infection has been classified as a Group 1 carcinogen by the International Agency for Research on Cancer [5, 10].

### Conclusion

We reported a case of urinary schistosomiasis with typical histopathological features. Despite the limited prevalence of areas in sub-Saharan Africa and parts of the Middle East, the disease can still be seen in developed countries where the population is displaced.

### Abbreviation

S. haematobium: Schistosoma haematobium

## Acknowledgements

Not applicable.

### Funding

This article has no funding source.

### Availability of data and materials Not applicable.

### Authors' contributions

HC, AD and MRE performed the histological examination of the tumor and were major contributors to writing the manuscript. All authors read and approved the final version of the manuscript.

### **Ethics approval and consent to participate** Not applicable.

### Consent for publication

Written informed consent was obtained from the patient for publication of this Case Report. A copy of the written consent is available for review by the Editor-in-Chief of this journal.

### **Competing interests**

The authors declare that they have no competing interests.

### Publisher's Note

Springer Nature remains neutral with regard to jurisdictional claims in published maps and institutional affiliations.

### Received: 20 April 2018 Accepted: 20 November 2018 Published online: 28 November 2018

### References

- Merrot T, Retornaz K, Chaumoitre K, Garnier JM, Alessandrini P. Tumorlike form of bladder schistosomiasis in children. Arch Pediatr. 2003;10:710–2.
- Jauréguiberry S, Perez L, Paris L, Bricaire F, Danis M, Caumes É. Bilharzioses invasives. Presse Med. 2005;34:1641–5.
- Agbessi C-A, Bourvis N, Fromentin M, Jaspard M, Teboul F, Bougnoux M-E, Hanslik T. Acute schistosomiasis in French travellers. Rev Med Interne. 2006;27:595–9.
- Zepeda CM, Coffey KH. Schistosoma haematobium infection that mimics bladder Cancer in a 66-year-old ethnic Egyptian man. Lab Medicine Fall. 2015;46(4):338–42.
- Zaghloul MS. Bladder cancer and schistosomiasis. J Egypt Natl Cancer Inst. 2012;24:151–9.
- Abdou A, Tligui M, Le Loup G, Raynal G. Urinary bilharziasis: a French series. Prog Urol. 2012;22:598–601.
- Patarda PM, Debuissonb C, Mouttaliba S, Berryc A, Garnierd A, Galiniera P, Abboa O. Bilharzia bladder contracted in Corsica: about a pediatric case. Arch Pediatr. 2015;22:323–8.
- Bourée P, Djibo N, Kanner A. Current appearance of schistosomiasis. Antibiotiques. 2007;9:156–63.
- Dessyn J-F, Duquenne S, Hoarau G. Incidental pseudolymphomatous bladder inflammatory polyp revealing urinary schistosomiasis. Int J Infect Dis. 2016;53:39–40.
- 10. Wang ZQ, Wang Y, Jia LJ, Cui J. Schistosoma haematobium infection in workers returning from Africa to China. J Travel Med. 2013;20(4):256–8.

### Ready to submit your research? Choose BMC and benefit from:

- fast, convenient online submission
- thorough peer review by experienced researchers in your field
- rapid publication on acceptance
- support for research data, including large and complex data types
- gold Open Access which fosters wider collaboration and increased citations
- maximum visibility for your research: over 100M website views per year

### At BMC, research is always in progress.

Learn more biomedcentral.com/submissions

